MOTTE RAJU

24/07/2024 10:36:32

44 Years Male

SRINIVASA HEART CENTRE,HNK,WGL.

Rate	67
RR	896
PR	161
QRSD	93
QT	387
QTcB	409
QTcF	401
--AXIS--	
P	32
QRS	-14
T	88

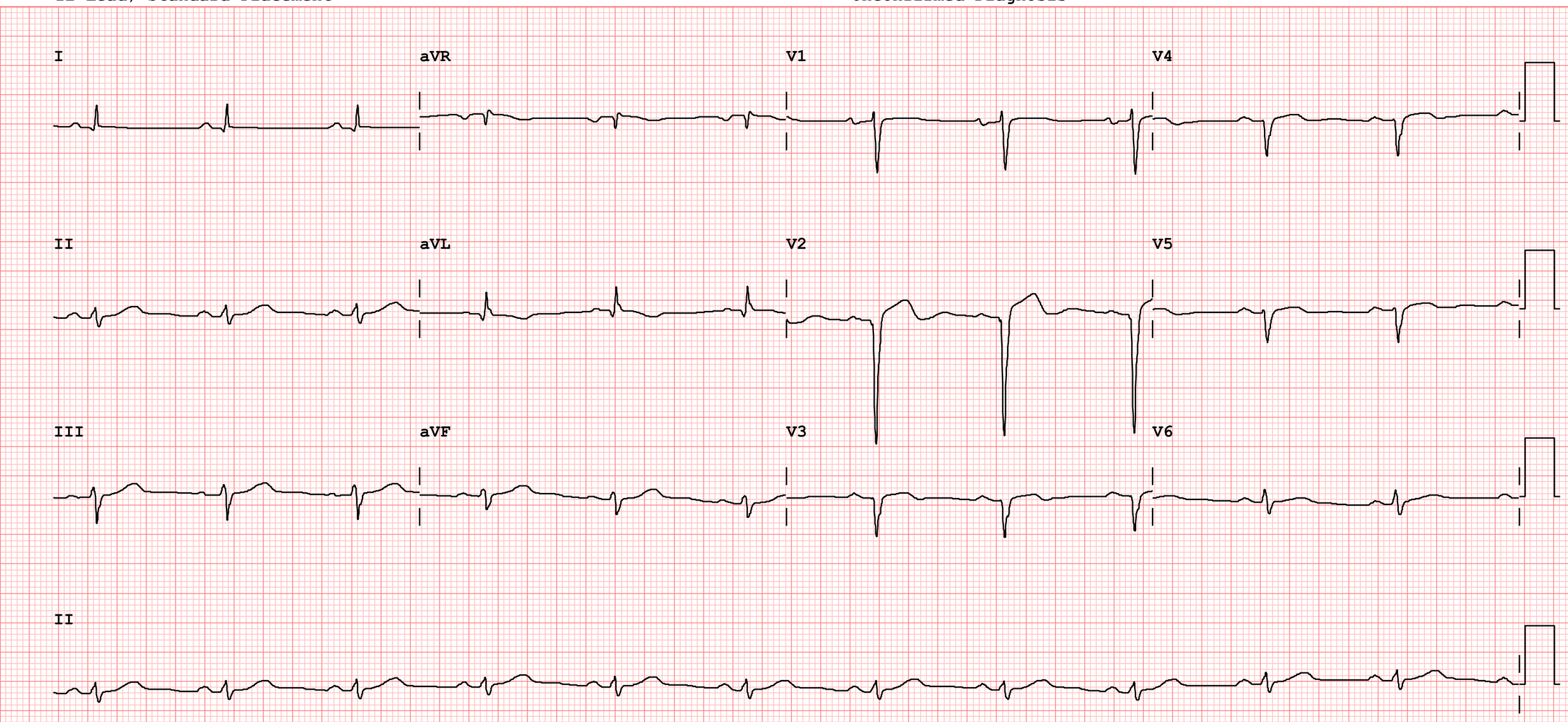
. SINUS RHYTHM.....normal P axis, V-rate 50- 99

. PROBABLE ANTEROSEPTAL INFARCT, RECENT.....Q, ST>0.15mV, T neg, V1-V2

- ABNORMAL ECG -

12 Lead; Standard Placement

Unconfirmed Diagnosis



Device: Speed: 25 mm/sec Limb: 10 mm/mV Chest: 10.0 mm/mV

F 60~ 0.15-150 Hz

100B CL P?